**Original** Article



Sahel Journal of Veterinary Sciences<sup>5</sup> Crossref

*Sahel J. Vet. Sci.* Vol. 21, No. 1, Pp 13-18 (2024) 10.54058/saheljvs.v21i1.438

<u>Article History</u> Received: 19-01-2024 Revised: 13-03-2024 Accepted: 20-03-2024 Published: 06-04-2024

# Different Castration Methods Induced Variations in Behavioural Responses, Scrotal Circumference and Testicular Histo-architecture in Red Sokoto Bucks

<sup>1\*</sup>Nev, T. O.,<sup>2</sup>Orakpoghenor, O. and <sup>3</sup>Terfa, A. J.

<sup>1</sup>Department of Veterinary Surgery and Diagnostic Imaging, Joseph Sarwuan Tarka University, Makurdi. Nigeria.
<sup>2</sup>Department of Veterinary Pathology, Ahmadu Bello University, Zaria. Nigeria.
<sup>3</sup>Department of Veterinary Pathology, Joseph Sarwuan Tarka University Makurdi. Nigeria.

\*Author for Correspondence: nev.terfa@uam.edu.ng

# ABSTRACT

In this study, we assessed the behavioural responses, scrotal circumference, and testicular histo-architecture of red Sokoto bucks after undergoing castration through Burdizzo, in situ spermatic cord ligation, and orchidectomy. Sixteen red Sokoto bucks aged 6 months to 1 year, weighing between 11-12 kg, were randomly assigned to four groups, each comprising four bucks: Group A (Burdizzo), B (in situ spermatic cord ligation), C (orchidectomy), and D (control). Following the castration procedures, the bucks were observed for behavioural changes, and scrotal circumference was measured. Testicular tissue sections were collected from bucks in Groups A and B at 3-, 6-, and 9-weeks post-castration, and processed for histological examination. The findings revealed diverse behavioural responses in Groups A, B, and C, including back arching, vocalization, teeth grinding, altered posture, changes in appetite, and dorsal lip curling. There was a significant (p < 0.05) progressive decrease in mean scrotal circumference in Groups A, B, and C. Histologically, the testes exhibited empty seminiferous tubules with fibrous architecture from three to nine weeks post-castration in Groups A and B. Castration via Burdizzo, in-situ spermatic cord ligation and orchidectomy induced distinct behavioural responses and changes in scrotal circumference in the red Sokoto bucks. The behavioural responses observed in the present study were noted to be mild in Group A, while Groups B and C presented moderate responses, thus, suggesting a varying degree of pain induction. This implies that Burdizzo castration induced less pain when compared to *in-situ* spermatic cord ligation and orchidectomy. Testicular histo-architecture was altered by Burdizzo and in-situ spermatic cord ligation in red Sokoto bucks. Therefore, the choice of castration method for red Sokoto bucks should be based on the specific characteristics of interest, availability of equipment, convenience, and technical efficiency.

Keywords: Behavioural responses; Castration; Scrotal circumference; Testicular histo-architecture; Red Sokoto bucks

# INTRODUCTION

Goat production plays a vital role in global agriculture, providing valuable products and supporting the livelihoods of many (Nguyen et al., 2023). Goats are versatile animals that contribute to the livelihoods of millions of people worldwide (Devendra, 2013). Castration is a common practice in goat farming, especially for male goats that are not intended for breeding or specific purposes (Ahmed et al., 2023). The process involves the removal of the testicles, resulting in a male goat (buck) that is sterile and generally more manageable (Needham et al., 2017). Castration of goats is performed for several reasons including behavioural management, improvement of meat quality, prevention of uncontrolled breeding, ease of handling and reduction of odor amongst others (Ahmed et al., 2023). Castration can be achieved through surgical means, banding or Burdizzo clamp (Coetzee et al., 2010). The age of castration, hygiene and sterility, and pain management constitute the considerations for castration in goats (Underwood et al., 2015; Chen et al., 2022).

Goats, like many other animals, may exhibit various behavioural changes when experiencing pain (Ajuda *et al.*, 2020). Thus, the recognition of these signs is essential for prompt intervention and mitigation (Steagall *et al.*, 2021). Understanding the behavioural responses to pain in bucks is crucial for ensuring their welfare and implementing appropriate pain management strategies (Molony *et al.*, 2002; Fonseca *et al.*, 2023). Also, the observation and documentation of variations in post-operative behaviors would contribute to the refining and optimization of castration practices (Ajuda *et al.*, 2020).

Scrotal circumference refers to the measurement around the widest part of the scrotum, encompassing both testicles, and it is usually expressed in centimeters or inches (Perumal, 2014). The monitoring and management of scrotal circumference in goats are essential components of successful goat breeding programs (Tirpan *et al.*, 2020). Breeders and goat farmers use this measurement to make informed decisions about the selection of bucks,

**Copyright** © 2023 Nev et al. This is an open access article distributed under the Creative Commons Attribution License, which permits unrestricted use, distribution, and reproduction in any medium, provided the original work is properly cited.

contributing to improved reproductive performance and overall herd productivity (Alemayehu *et al.*, 2021; Hussein *et al.*, 2023). The impact of various castration methods on scrotal circumference in bucks remains an understudied area.

The testicular histoarchitecture in goats refers to the microscopic structure of the testes, and this is crucial for understanding the reproductive physiology of male goats (Gofur *et al.*, 2023). The testes are responsible for the production of sperm and hormones essential for reproduction (O'Hara and Smith, 2015). Examination of the testicular histoarchitecture following different castration methods is crucial for evaluating the long-term effects on reproductive function (Martins-Santos *et al.*, 2017; Hamed *et al.*, 2023). This knowledge is vital for developing informed recommendations on the selection of castration methods in diverse goat farming scenarios.

Addressing the knowledge gap in the behavioural responses, scrotal circumference changes, and testicular histoarchitecture of male goats undergoing different castration methods is essential for advancing both animal welfare and agricultural practices. Therefore, in this study, we assessed the behavioural responses, scrotal circumference, and testicular histo-architecture of Sokoto red bucks after undergoing castration through Burdizzo, *in situ* spermatic cord ligation, and orchidectomy.

## MATERIALS AND METHODS

#### Location of the Study

This study was conducted in the Large Animal Surgery Unit, Department of Veterinary Surgery and Radiology, Ahmadu Bello University (A.B.U.) Zaria, Kaduna State, Nigeria.

#### **Ethical Statement**

The approval for the use of bucks in this study was granted by the Ahmadu Bello University Committee on Animal Care and Use (ABUCAUC/2022/047), A.B.U. Zaria.

## **Experimental Animals**

This study involved sixteen (16) Sokoto red bucks, aged between 6 months and 1 year, with weights ranging from 11 to 12 kg. The bucks were sourced from Giwa market, Giwa Local Government Area, Kaduna State, and were housed in the small ruminant pens at the Department of Veterinary Surgery and Radiology, A.B.U. Zaria. Prior to arrival of the bucks, these pens were thoroughly cleaned, disinfected, and treated with insecticide. After their arrival, the bucks were stabilized and allowed a two-week acclimatization period. They had continuous access to feed and water, with the provided feed consisting of groundnut hay, bean husks, and maize offal.

#### **Grouping of Bucks**

After the acclimatization period, the bucks were randomly allocated into four groups, each comprising four animals (Groups A, B, C, and D). Castration methods differed among the groups: Bucks in Group A underwent castration using Burdizzo, B were subjected to castration via *in situ* spermatic cord ligation, C were castrated using orchidectomy, while Group D served as the control and were not castrated.

## **Procedure for Burdizzo Castration**

This was performed using the Burdizzo castrator (Agri Health castrator; Agri Health Ltd, Ireland) as described by Olaifa and Opara, (2011). After proper restraint of each buck, the hind limbs were spread apart, and the scrotal area was exposed to the surgeon. Castration was achieved by applying the Burdizzo laterally onto the scrotal neck. The first finger and thumb were used to hold the cord laterally in the scrotal neck, while the second hand slowly directed the position of the jaws until they were about 8-10 mm apart to grip the skin and cord firmly. The surgeon ordered and maintained rapid closure for 15-30 seconds while ensuring that the cord was properly crushed.

## Procedure for in-situ Spermatic Cord Ligation

*In-situ* spermatic cord ligation was carried out following aseptic preparation of the skin enveloping the spermatic cord (Ponvijay,2007). Each buck was restrained on the surgical table in lateral recumbency, and local anaesthesia was achieved through a linear subcutaneous infiltration of 1 mL of 2% Lidocaine HCl on each lateral aspect of the scrotum. Non-absorbable suture material (Nylon size 2/0), (Anhui Kangning Industries, China) was used for a double external trans-fixing ligation of the entire spermatic cord, 2 cm apart. The procedure was repeated on the other cord.

## **Procedure for Orchidectomy**

Orchidectomy was performed as described by Malbrue and Zorilla (2018) with modifications. The scrotal area was shaved, and scrubbed with soap and water, and chlorhexidine (Saro Life Care Limited, Nigeria) was applied to disinfect. The buck was sedated intramuscularly with 0.05 mg/kg Xylazine (Bioveta, Komenskeho, Czech Republic). A linear subcutaneous infiltration of 2% lidocaine HCl (Afirst life science Ltd, India) was achieved at 4mg/kg on the lateral aspect of the scrotal sac and was used to achieve local anaesthesia. Each goat was restrained on the surgical cradle in dorsal recumbency. The scrotum was then grasped, and a vertical incision through skin and fascia at the lateral part of the scrotum was made. This allowed the exteriorization of one of the testicles which were stripped off the vaginal tunic with a gauze sponge. The spermatic cord was ligated in three places with an absorbable suture ligature (Chromic catgut size 2/0, Anhui Kangning Industries, China), which was covered by a vaginal tunic. The spermatic cord was cut 1 cm below the ligature and the stump was checked for bleeding. Similarly, the opposite testicle was removed.

## **Observation of Behavioural Responses**

The bucks were observed for behavioural responses which were indicative of pain (Fonseca *et al.*, 2023). The indicators used were back arching, vocalization, teeth grinding, posture, change in appetite, and dorsal lip curling. The number of bucks displaying each response in each group were counted, and the grade were as follow; 0 - no response, 1 buck displaying the response - mild, 2 bucks displaying the response - severe, and 4 bucks displaying the response - very severe.

## **Measurement of Scrotal Circumference**

The scrotal circumference was measured, using a measuring tape, 24 hours before castration in groups A and B, and then weekly up to nine weeks. Both testicles were manipulated by downward massage so that they were completely within and against the lowest point in the scrotum, lying side by side, and with no evidence of wrinkling of the scrotum. The testes were then held firmly in the scrotum with one hand (usually the measurement is right-handed). The other (usually left) hand is moved from the side and above to encircle the scrotal neck gathering up any loose scrotum and finally holding both testes firmly into the lower scrotum. The thumb of the hand holding the neck of the scrotum was not allowed to cause any pressure on the middle of the scrotum. Then the tape was looped around the testes and placed at the level judged to have the largest circumference. The tape was drawn firmly in contact with the entire circumference to cause moderate indentation of the scrotum.

#### **Collection of Testes for Histology**

Testes were surgically removed from bucks in groups A and B at weeks 3, 6 and 9 postcastrations. Thereafter, testicular sections were collected in 10% buffered neutral formalin and processed for histological examination (Luna, 1968).

#### **Data Analyses**

Data were presented in a table, chart, and photomicrographs. Scrotal circumferences were expressed as mean and standard error of the mean (mean  $\pm$  SEM) and subjected to students t-test. Graph pad prism version 5.0 (San Diego California, USA) was used for the analysis. Values of  $p \leq 0.05$  were considered significant.

# RESULTS

#### **Behavioural responses**

There was moderate back arching only at 0- and 4-hours post-castration in Groups A, B and C, and this was not further observed for the five days observation period. There was moderate vocalization at 0- and 4-hours post-castration in Groups B and C, and none for the five days observation period. It was observed that Group A did not show any signs of vocalization within the period under observation (Table 1).

All the castrated groups showed mild teeth grinding at 4 hours post-castration but none from day 1 to 5 of observation. There was moderate altered posture in Group C at 0 hour, 4 hours, and a mild altered posture from day 1 to 5 (standing and lying down, feet stamping). In Group B, no abnormal posture was observed at 0 hour, but a mild altered posture was observed at 4 hours and day one to day five. There was a mild change in posture at 0 hour and 4 hours and none observed from day 1 to 5 in Group A (Table 1).

There was moderate change in appetite at 0 to 4 hours and none from day 1 to 5 in Group C; no change in appetite at 0 hours, but a mild change at 4 hours and no change from days 1 to 5 in Group B; a mild change in appetite at 0 and 4 hours post-castration, and none from days 1 to 5 in Group A. Mild dorsal lip curling was exhibited by animals across all the groups at 0 and 4 hours post-castration and none from days 1 to 5 of observation (Table 1).

Group	Procedure	Back arching	Vocalization	Teeth grinding	Posture	Change in appetite	Dorsal lip curling
А	Burdizzo castration	0 H -moderate	0 H -moderate	0 H - None	0 H - mild	0 H - mild	0 H - mild
		4 H -moderate	4 H -moderate	4 H - mild	4 H - mild	4 H - mild	4 H -moderate
		Day 1-5 -none	Day 1-5 –none	Day 1-5 – none	Day1-5 - none	Day 1-5 - none	Day 1-5 -none
В	In situ Spermatic	0 H -moderate	0 H - none	0 H - none	0 H -moderate	0 H - none	0 H - none
	cord ligation	4 H -moderate	4 H - none	4 H - mild	4 H -moderate	4 H - mild	4 H - mild
		Day 1-5 -none	Day 1-5 -none	Day 1-5 -none	Day 1-5 -mild	Day 1-5 - none	Day 1-5 - none
С	Orchidectomy	0 H -moderate	0 H -moderate	0 H - none	0 H -moderate	0 H - mild	0 H - mild
		4 H -moderate	4 H -moderate	4 H - mild	4 H -moderate	4 H - mild	4 H - mild
		Day 1-5 -none	Day 1-5 - none	Day 1-5 – moderate	Day 1-5 - mild	Day 1-5 - none	Day 1-5 - none
D	None	0 H - none	0 H - none	0 H - none	0 H - none	0 H - none	0 H - none
		4 H - none	4 H - none	4 H - none	4 H - none	4 H - none	4 H - none
		Day 1-5 - none	Day 1-5 - none	Day 1-5 - none	Day 1-5 - none	Day 1-5 - none	Day 1-5 - none

Table 1: Behavioural responses of Sokoto red bucks before and after bilateral castration using Burdizzo method, in situ spermatic cord ligation and orchidectomy.

0 H = 0 hour, 4 H = 4 hours post-castration

#### **Scrotal Circumference**

Pre-castration, there was no statistically significant (p > 0.05) difference in the mean scrotal circumference in Groups A ( $20.00 \pm 0.91$  cm) and B ( $21.75 \pm 0.85$  cm) (Table 2). From 1 to 6 weeks post-castration, the mean scrotal circumference was significantly (p < 0.05) higher in Groups B ( $20.50 \pm 0.87$  cm;  $13.00 \pm 0.29$  cm) compared to A ( $18.00 \pm 0.41$  cm;  $12.00 \pm 0.60$  cm). This was followed by no significant (p > 0.05) differences in mean scrotal circumference of castrated goats from 7 to 9 weeks post-castration. However, the mean scrotal circumference showed progressive statistically significant (p < 0.05) decrease in Groups A and B from 1 to 9 weeks post-castration (Figure 1).

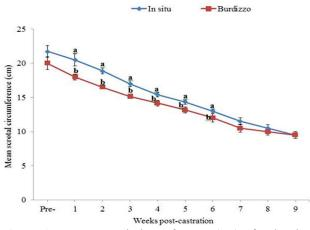

Figure 1: Mean scrotal circumference (cm) of red Sokoto bucks before and after bilateral castration using burdizzo method (Group A) and *in situ* spermatic cord ligation (Group B). Values with different alphabets in the same week differ significantly at p < 0.05.

#### **Outcome of Histological Examination**

The testes of bucks from control group showed intact histoarchitecture and seminiferous tubules containing spermatozoa (Figure 2). In Groups A and B, the testes showed marked interstitial fibrosis, and shrinkage of seminiferous tubules at three, six and nine weeks (Figures 2 and 3).

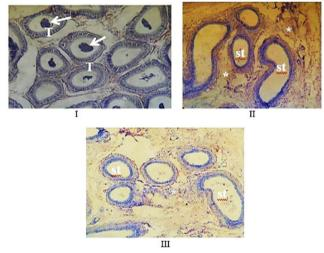

**Figure 2**: Photomicrographs of testicular sections from control (I), Burdizzo- (II) and *in situ* spermatic cord ligation-castrated (III) Sokoto red bucks at three weeks post-castration. Note intact

Sahel J. Vet. Sci. Vol. 21, No. 1, Pp 13-18 seminiferous tubules (T) and spermatozoa (arrows) in I, and marked interstitial fibrosis (asterisks), and shrinkage of seminiferous tubules (st) in II and III. H & E x 200.

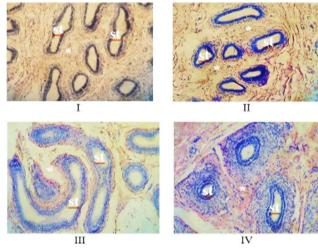

**Figure 3:** Photomicrographs of testicular sections from Burdizzoand *in situ* spermatic cord ligation-castrated Sokoto red bucks at six (I and II respectively) and nine (III and IV respectively) weeks post-castration showing marked interstitial fibrosis (asterisks), and shrinkage of seminiferous tubules (st). H & E x 200.

## DISCUSSION

The behavioural responses demonstrated by the castrated Sokoto red bucks in this study appear to be closely associated with the potential discomfort resulting from the performed procedures, as indicated by Brusin et al. (2022). Building upon the comprehensive investigation into painassociated signs in goats conducted by Besson (1997), a myriad of indicators such as vocalization, abnormal standing posture, teeth grinding, tail swishing, altered facial expressions, decreased body weight or milk production, reluctance to move, reduced appetite, diminished grazing, kicking or stamping of feet, restlessness, head turning, limping, and depression were considered. Furthermore, Roughan and Flecknell (2003) suggested anorexia, vocalization, and a dull, depressed attitude as hallmark signs of pain in ruminants. Notably, the behavioural responses observed in the present study were noted to be mild in Group A, while Groups B and C presented moderate responses, thus, suggesting a varying degree of pain induction. This implies that Burdizzo castration might have induced less pain when compared to in situ spermatic cord ligation and orchidectomy. This variance could be attributed to the less invasive nature of Burdizzo castration, causing minimal disruption to tissues when compared to the other methods under consideration.

Moreover, the progressive decrease in scrotal circumference observed in Groups A and B, in contrast to their respective pre-castration values, raises intriguing possibilities of testicular atrophy. This potential atrophy could be a consequence of the reduced blood and nutrient supply to the testes, stemming from the ligation (*in situ* spermatic cord ligation) and crushing (Burdizzo) of the spermatic cord, as suggested by Cohen *et al.* (1985). This decrease might have subsequently led to ischaemic necrosis (Miller and Zachary, 2017) of the testes, fibrous tissue deposition, shrinkage, and, consequently, a decrease in scrotal circumference. This nuanced exploration of the physiological changes following castration sheds light on the intricate interplay between surgical methods and subsequent outcomes.

On histology, the testes of bucks in Groups A and B exhibited intriguing characteristics, with degenerated and empty seminiferous tubules displaying a fibrous architecture at three, six-, and nine-weeks post-castration. These histological alterations accentuate the decreased blood and nutrient supplies to the testes due to the ligation (in situ spermatic cord ligation) and crushing (Burdizzo) of the spermatic cord (Cohen et al., 1985). The induced ischaemic necrosis might have triggered a cascade of events, including necrosis of the germinal epithelium, complete absence of spermatogenesis, and the replacement of interstitial tissues by fibrous connective tissue. Interestingly, these findings parallel those reported by Ramadan et al. (2014), who investigated pinhole castration by in situ spermatic cord ligation in dogs. Therefore, the nuanced examination of the testicular histo-architecture post-castration in this study implies that castration was effectively achieved through in situ spermatic cord ligation and the Burdizzo method, thus, offering valuable insights into the intricacies of the employed techniques and their consequences on testicular structure and function over time.

# CONCLUSION

Castration via Burdizzo, in-situ spermatic cord ligation, and orchidectomy induced distinct behavioural responses and changes in scrotal circumference in the red Sokoto bucks, the behavioural responses observed in the present study were noted to be mild in Group A, while Groups B and C presented moderate responses, thus, suggesting a varying degree of pain induction. This implies that Burdizzo castration induced less pain when compared to in-situ spermatic cord ligation and orchidectomy. Also, testicular histo-architecture was altered by Burdizzo and in-situ spermatic cord ligation in red Sokoto bucks. Therefore, the choice of castration method for red Sokoto bucks should be based on the specific characteristics of interest, availability of equipment, convenience and technical efficiency.

## Acknowledgement

The authors wish to appreciate the technical staff of the Dept of Vet. Anatomy A.B. U Zaria for the histological preparations, also Yau Hamza and Lawal Musa of the Dept of Vet. Surgery and Radiiology A.B.U Zaria are appreciated for assistance during the procedures.

# **Conflict of Interest**

The authors have no conflict of Interest to declare.

# **Authors' Contribution**

NTO, OO and AJT were involved in carrying out the Surgical procedures and writing of the manuscript. OO analysed the data. All authors reviewed, read, and approved the manuscript.

# REFERENCES

Ahmed, T., Ahmad, W. and Ahmad, B. (2023). Assessing the value of castrated and intact male goat attributes in livestock markets of Pakistan. Journal Sahel J. Vet. Sci. Vol. 21, No. 1, Pp 13-18

of Agribusiness in Developing and Emerging Economies, 13(5): 671-684. https://doi.org/10.1108/JADEE-09-2021-0239

- Ajuda, I., Battini, M., Mattiello, S., Arcuri, C. and Stilwell, G. (2020) Evaluation of pain mitigation strategies in goat kids after cautery disbudding. Animals, 10: 277. https://doi.org/10.3390/ani10020277
- Alemayehu, G., Mamo, G., Alemu, B., Desta, H. and W. (2021). Towards objective Barbara, measurement of reproductive performance of traditionally managed goat flocks in the drylands of Ethiopia. Tropical Animal Health and Production, 53: 156. https://doi.org/10.1007/s11250-021-02556-v
- (1997). Besson, J.M. The Complexity of Physiopharmacologic Aspects of Pain. Drugs. 53(2): 1-9. https://doi.org/10.2165/00003495-199700532-00004
- Brusin, V., Ceballos, M.C., Trindade, P.H.E., Rocha Góis, K.C., Conde, G., Tessarine Barbosa, V., Rosa, G.D.S. and Paranhos da Costa, M.J.R. (2022). Flunixin meglumine is superior to meloxicam for providing analgesia after surgical castration in 2month-old goats. Animals, 12: 3437. https://doi.org/10.3390/ani12233437
- Chen, Y.-A., Chen, J.-Y., Chen, W.-Q., Wang, W.-Y. and Wu, H.-H. (2022). Effects of castration age on the growth performance of Nubian Crossbred male goats. Animals, 12: 3516. https://doi.org/10.3390/ani12243516
- Coetzee, J.F., Nutsch, A.L., Barbur, L.A. and Bradburn, R.M. (2010). A survey of castration methods and associated livestock management practices performed by bovine veterinarians in the United States. BMC Veterinary Research, 6: 12. https://doi.org/10.1186/1746-6148-6-12
- Cohen, R., King, B., Thomas, L, and. Janzen, E. (1990). Efficacy and stress of chemical versus surgical castration of cattle. Canadian Journal of Animal Science 70: 1063-1072. https://doi.org/10.4141/cjas90-129
- Devendra, C. (2013). Investments on pro-poor development projects on goats: Ensuring success for improved livelihoods. Asian-Australasian Journal of Animal Science. 26(1): 1-18 https://doi.org/10.5713/ajas.2013.r.01
- Fonseca, M.W., Trindade, P.H.E., Pinho, R.H., Justo, A.A., Tomacheuski, R.M., Silva, N.E.O.F.D., Gonçalves, H.C. and Luna, S.P.L. (2023). Development and validation of the Unesp-Botucatu goat Acute Pain Scale. Animals (Basel), 13(13): 2136.

https://doi.org/10.3390/ani13132136

Gofur, M.R., Sadi, M.S., Aktar, S., Khatun, A., Awal, M.A., Alam, M.E., Rauf, S.M.A. and Matsuo, K. (2023). Biometrical and histomorphometrical changes of testis in the dynamics of postnatal ontogenesis from birth to puberty of Black Bengal goat. Journal Advanced of Veterinary Animal and Research, 10(2):237-243.

https://doi.org/10.5455/javar.2023.j674

- Hamed, M.A., Amin, Y.A., Mohamed, R.H., El-Adl, M., Bazeed, S.M., Elnegiry, A.A., Shawki, H.H. and Al-Lethie, A.A. (2023). Evaluation of chemical castration using intra-testicular injection of zinc gluconate into the testis of the male donkey versus surgical castration: antimullerian hormone as an endpoint marker. *BMC Veterinary Research*, 19(1): 140. https://doi.org/10.1186/s12917-023-03694-1
- Hussein, A., Aseffa, S., Kuraz, B. and Bedaso, B. (2023). Breeding and milking managements and Goat production constraints in Siltie Zone SNNPR, Ethiopia. *Heliyon*, 9(12): e22573. https://doi.org/10.1016/j.heliyon.2023.e22573
- Luna, L. G. (1968). Manual of Histologic Staining Method of the Armed Forces Institute of Pathology. 3rd edition. McGraw Hill Book Company, New York, Pp. 12-21.
- Malbrue, R. A. and Zorilla, C. B. A. (2018). Scrotal ablation and orchiectomy in the domestic laboratory goat (*Capra hircus*). *Veterinary and Animal Science*, 5: 26-30. https://doi.org/10.1016/j.vas.2018.02.002
- Martins-Santos, E., Pimenta, C.G., Campos, P.R.N., Franco, M.B., Gomes, D.A., Mahecha, G.A.B. and Oliveira, C.A. (2017). Persistent testicular structural and functional alterations after exposure of adult rats to atrazine. *Reproductive Toxicology*, 73: 201-213. https://doi.org/10.1016/j.reprotox.2017.08.010
- Miller, M. A. and Zachary, J. F. (2017). Mechanisms and morphology of cellular injury, adaptation, and death. *Pathologic Basis of Veterinary Disease*, 2-43.e19. https://doi.org/10.1016/B978-0-323-35775-3.00001-1
- Molony, V., Kent, J.E. and McKendrick, I.J. (2002). Validation of a method for assessment of an acute pain in lambs. *Applied Animal Behaviour Science*, 76(3): 215-238. https://doi.org/10.1016/s0168-1591(02)00014-x
- Needham, T., Lambrechts, H. and Hoffman, L.C. (2017). Castration of male livestock and the potential of immunocastration to improve animal welfare and production traits: Invited Review. *South African Journal of Animal Science*, 49(6): 1-4. http://dx.doi.org/10.4314/sajas.v47i6.1
- Nguyen, V.D., Nguyen, C.O., Chau, T.M.L., Nguyen, D.Q.D., Han, A.T. and Le, T.T.H. (2023). Goat production, supply chains, challenges, and opportunities for development in Vietnam: A

Sahel J. Vet. Sci. Vol. 21, No. 1, Pp 13-18 review. Animals, 13:2546. https://doi.org/10.3390/ ani13152546

- O'Hara, L. and Smith, L.B. (2015). Androgen receptor roles in spermatogenesis and infertility. *Best Practice and Research Clinical Endocrinology and Metabolism*, 29(4): 595-605. https://doi.org/10.1016/j.beem.2015.04.006
- Olaifa, A. K. and Opara, M. N. (2011) Haematological and biochemical parameters of West African Dwarf bucks castrated by the Burdizzo method. *Veterinarski Arhiv*, 81: 743-750. https://api.semanticscholar.org/CorpusID:833238 14
- Perumal, P. (2014). Scrotal circumference and its relationship with testicular growth, age, and body weight in Tho Tho (*Bos indicus*) bulls. *International Scholarly Research Notices*, 2014: 249537. https://doi.org/10.1155/2014/249537
- Ponvijay, K. S. (2007). Pinhole castration: a novel minimally invasive technique for *in situ* spermatic cord ligation. *Veterinary Surgery*, 36(1): 74-79. https://doi.org/10.1111/j.1532-950X.2007.00238.x
- Ramadan, E., El- Wahed, A.B.D., Ahmed, S., Howaida, M., Asmaa, A. and Sahwan, S. (2014). Evaluation of pinhole castration technique compared with traditional method for castration in dogs. *Alexandria Journal of Veterinary Sciences*, 42: 90-98. https://doi.org/10.5455/ajvs.163269
- Roughan, J.V. and Flecknell, P.A. (2003) Evaluation of a short duration behaviour-based post-operative pain scoring system in rats. *European Journal of Pain* (*London, England*), 7(5): 397-406. https://doi.org/10.1016/S1090-3801(02)00140-4
- Steagall, P.V., Bustamante, H., Johnson, C.B. and Turner, P.V. (2021). Pain management in farm animals: Focus on cattle, sheep and pigs. *Animals (Basel)*, 11(6):1483. https://doi.org/10.3390/ani11061483
- Tirpan, M.B., Şahin, D. and Korkmaz, F. (2020). The main aspects of andrological evaluation of bucks. *Livestock Studies*, 60(2): 74-80. https://doi.org/10.46897/livestockstudies.846420
- Underwood, W.J., Blauwiekel, R., Delano, M.L., Gillesby, R., Mischler, S.A. and Schoell, A. (2015). Biology and diseases of ruminants (sheep, goats, and cattle). *Laboratory Animal Medicine*, 15: 623-694. https://doi.org/10.1016/B978-0-12-409527-4.00015-8