

Images in clinical medicine



Post-intubation tracheal stenosis: a rare clinical image

🔟 Ashwin Karnan, Pankaj Wagh

Corresponding author: Ashwin Karnan, Department of Respiratory Medicine, Jawaharlal Nehru Medical College, Datta Meghe Institute of Higher Education and Research, Sawangi (Meghe), Wardha, Maharashtra, India. ashwin2700@gmail.com

Received: 22 Jan 2024 - Accepted: 10 Feb 2024 - Published: 22 Mar 2024

Keywords: Intubation, tracheostomy, stenosis, granulation, cough, dyspnoea

Copyright: Ashwin Karnan et al. Pan African Medical Journal (ISSN: 1937-8688). This is an Open Access article distributed under the terms of the Creative Commons Attribution International 4.0 License (https://creativecommons.org/licenses/by/4.0/), which permits unrestricted use, distribution, and reproduction in any medium, provided the original work is properly cited.

Cite this article: Ashwin Karnan et al. Post-intubation tracheal stenosis: a rare clinical image. Pan African Medical Journal. 2024;47(135). 10.11604/pamj.2024.47.135.42756

Available online at: https://www.panafrican-med-journal.com//content/article/47/135/full

Post-intubation tracheal stenosis: a rare clinical image

Ashwin Karnan^{1,&}, Pankaj Wagh¹

¹Department of Respiratory Medicine, Jawaharlal Nehru Medical College, Datta Meghe Institute of Higher Education and Research, Sawangi (Meghe), Wardha, Maharashtra, India

[&]Corresponding author

Ashwin Karnan, Department of Respiratory Medicine, Jawaharlal Nehru Medical College, Datta Meghe Institute of Higher Education and Research, Sawangi (Meghe), Wardha, Maharashtra, India

Image in medicine

A 27-year-old male presented to the outpatient department with complaints of cough and breathlessness on exertion for the past 15 days. The patient gave a history of pneumonia 6 weeks back for which he was admitted, intubated in view of respiratory failure, treated with intravenous antibiotics, and extubated after 8 days. Postdischarge, the patient developed the abovementioned complaints. Fibre optic flexible bronchoscopy showed significant tracheal stenosis (cuff type), biopsy taken which was suggestive of granulation chronic tissue with fibroblast infiltration. The trachea is a tubular structure that





has a length of 10 to 12cm and a diameter of 22mm in males and 18mm in females. Tracheal stenosis following intubation or tracheostomy is a rare complication, but airway injury is commonly seen irrespective of the time period. High cuff pressure or prolonged intubation period may lead

to ischemia and inflammation. Granulation tissue is formed with fibroblast proliferation, causing scarring and ultimately stenosis. Bronchoscopy is the mainstay of investigation. Treatment options include resection surgery, laser ablation, balloon dilatation, and stenting.

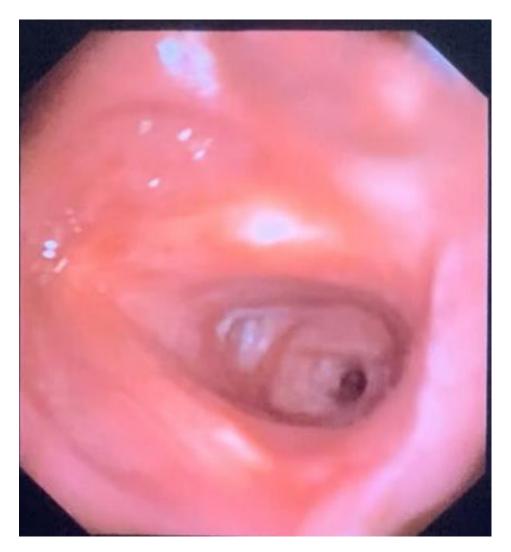

Figure 1: bronchoscopy image showing tracheal stenosis (cuff type)