

Images in clinical medicine

A rare case of anal condyloma in AIDS patient

Alok Kumar Diwedi, Kiran Khandare

Corresponding author: Alok Kumar Diwedi, Department of Shalyatantra, Mahatma Gandhi Ayurved College Hospital and Research Centre, Salod (H), Datta Meghe Institute of Medical Sciences, Wardha, India. alokd663@gmail.com

Received: 06 Aug 2020 - **Accepted:** 07 Aug 2020 - **Published:** 10 Sep 2020

Keywords: Anal condyloma, human immunodeficiency virus, peri anal growth

Copyright: Alok Kumar Diwedi et al. Pan African Medical Journal (ISSN: 1937-8688). This is an Open Access article distributed under the terms of the Creative Commons Attribution International 4.0 License (<https://creativecommons.org/licenses/by/4.0/>), which permits unrestricted use, distribution, and reproduction in any medium, provided the original work is properly cited.

Cite this article: Alok Kumar Diwedi et al. A rare case of anal condyloma in AIDS patient. Pan African Medical Journal. 2020;37(46). 10.11604/pamj.2020.37.46.25397

Available online at: <https://www.panafrican-med-journal.com//content/article/37/46/full>

A rare case of anal condyloma in AIDS patient

Alok Kumar Diwedi^{1,&}, Kiran Khandare¹

¹Department of Shalyatantra, Mahatma Gandhi Ayurved College Hospital and Research Centre, Salod (H), Datta Meghe Institute of Medical Sciences, Wardha, India

&Corresponding author

Alok Kumar Diwedi, Department of Shalyatantra, Mahatma Gandhi Ayurved College Hospital and Research Centre, Salod (H), Datta Meghe Institute of Medical Sciences, Wardha, India

Image in medicine

A 55-year-old female patient came to outpatient department with complain of bleeding per rectum, swelling and itching at perianal region. Patient was known case of HIV and taking treatment for same. The clinical examination revealed perianal growth 6 cm long axis. The per rectal examination reveals internal hemorrhoid at 3, 7 and 11 o'clock. The patient had CD4 count of 254 elements/mm³ along with, the patient had Hb 9.2 mg/dl total leucocyte count 1200cu/mm. On clinical examination, patient was diagnosed with anal condyloma.



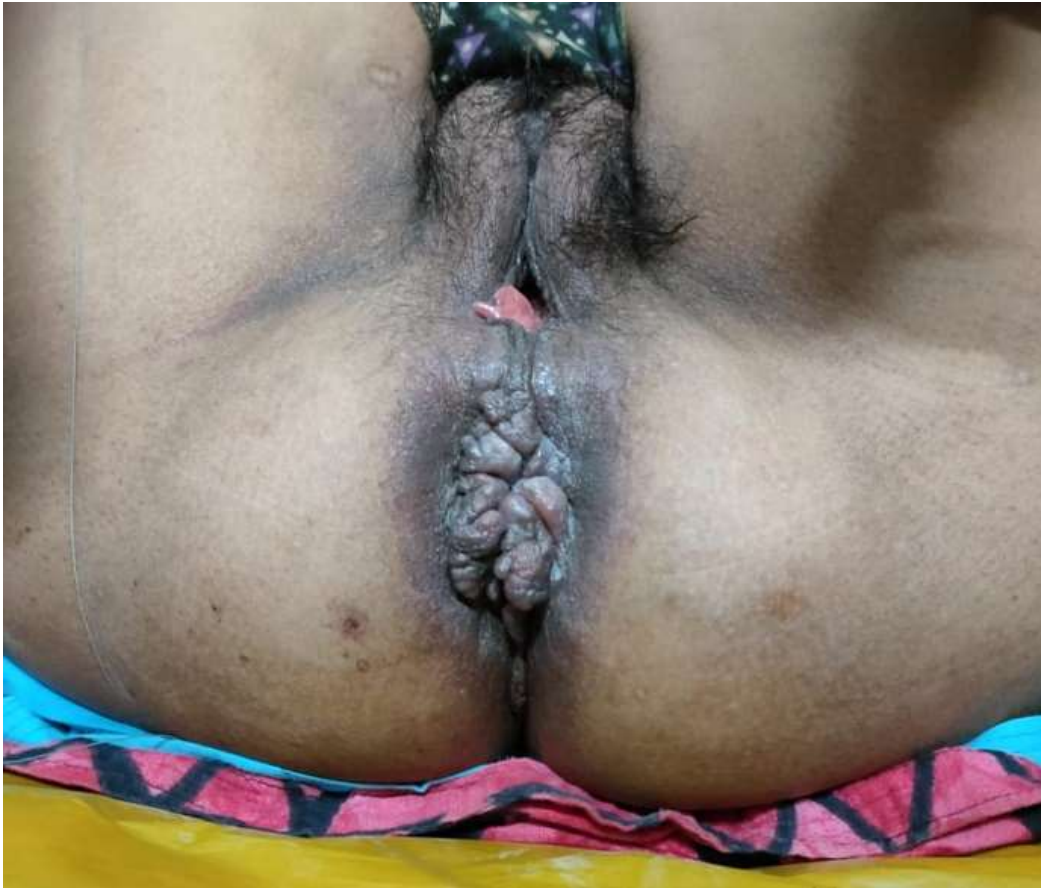

Figure 1: frontal view of anal condyloma in peri-anal region